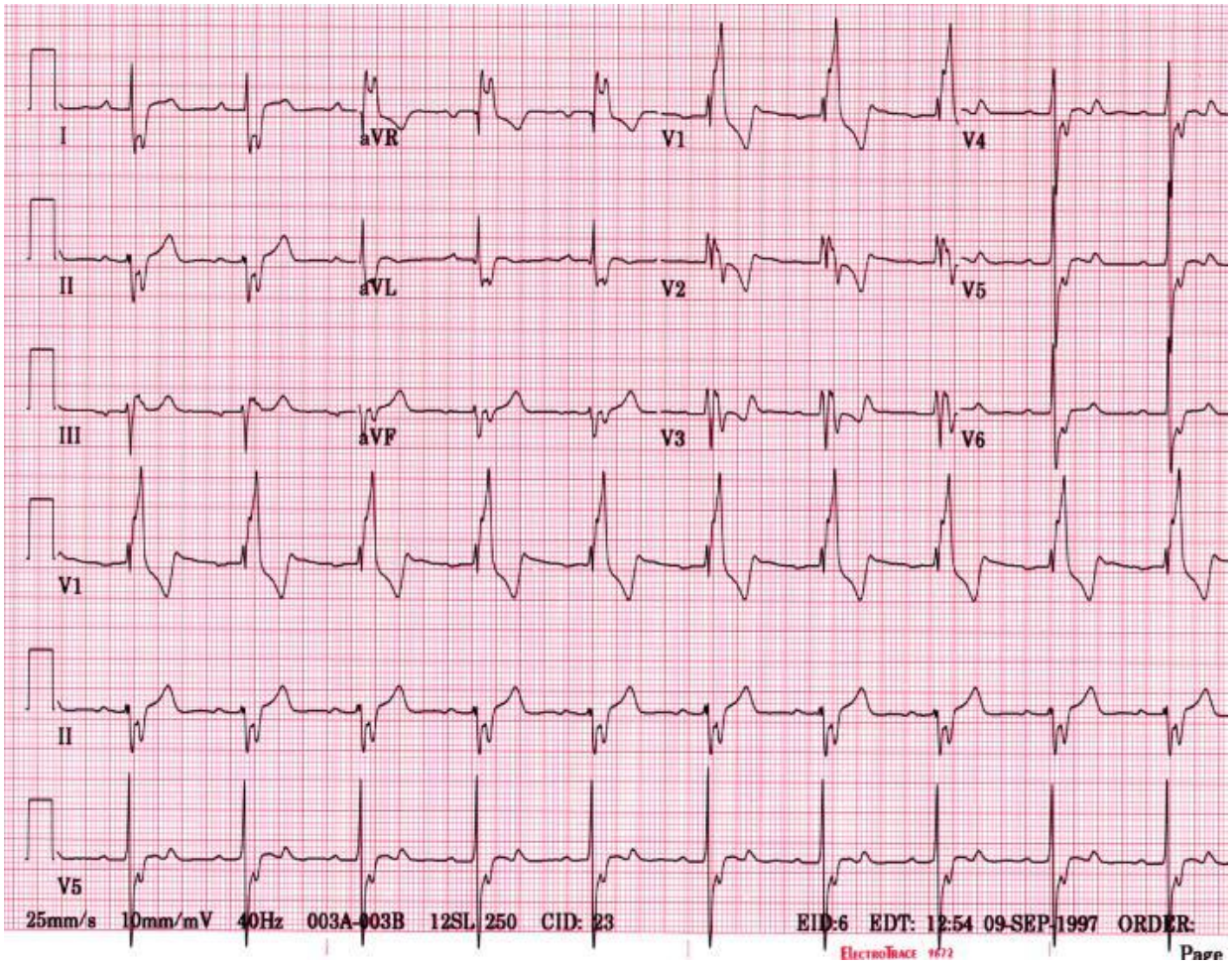
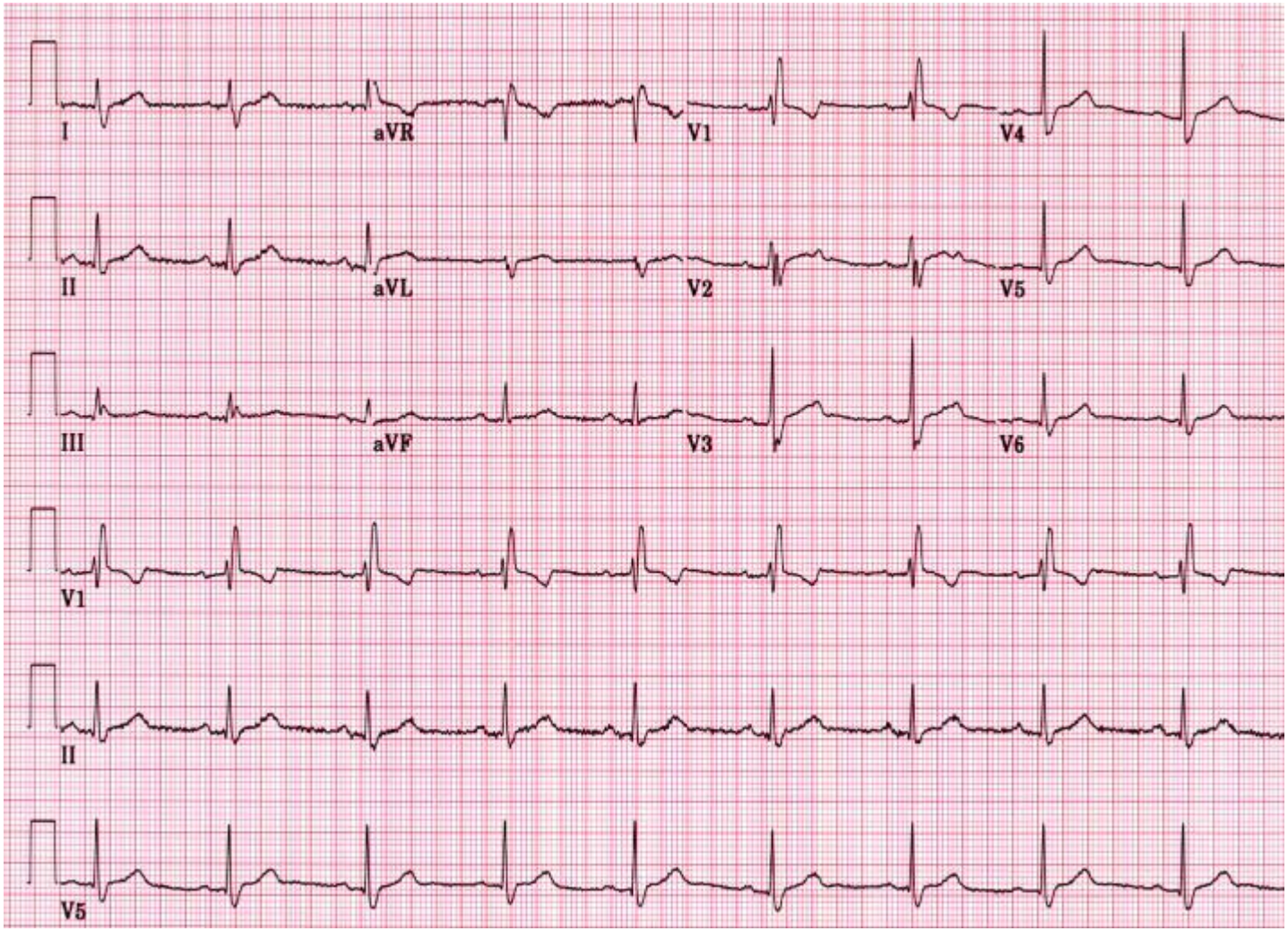
EKG – 2 *Примери*

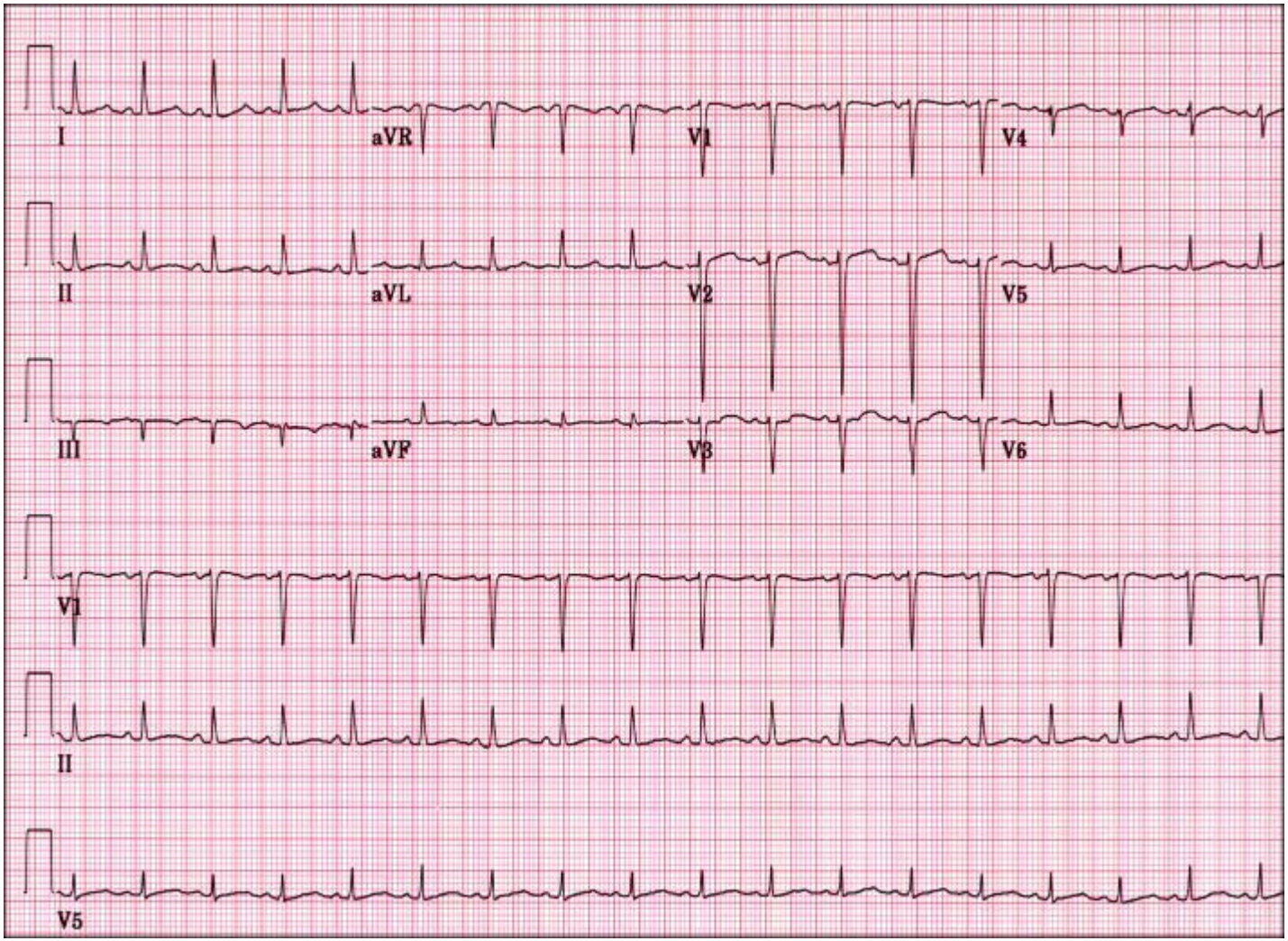


Vent Rate 62 BPM
PR Interval 218 mS
QRS Duration 184 mS
QT/QTc 462/468 mS
P-R-T axes 23 -93 67

Comments:
Sinus Rhythm
1st Degree AV Block
Right Bundle Branch Block

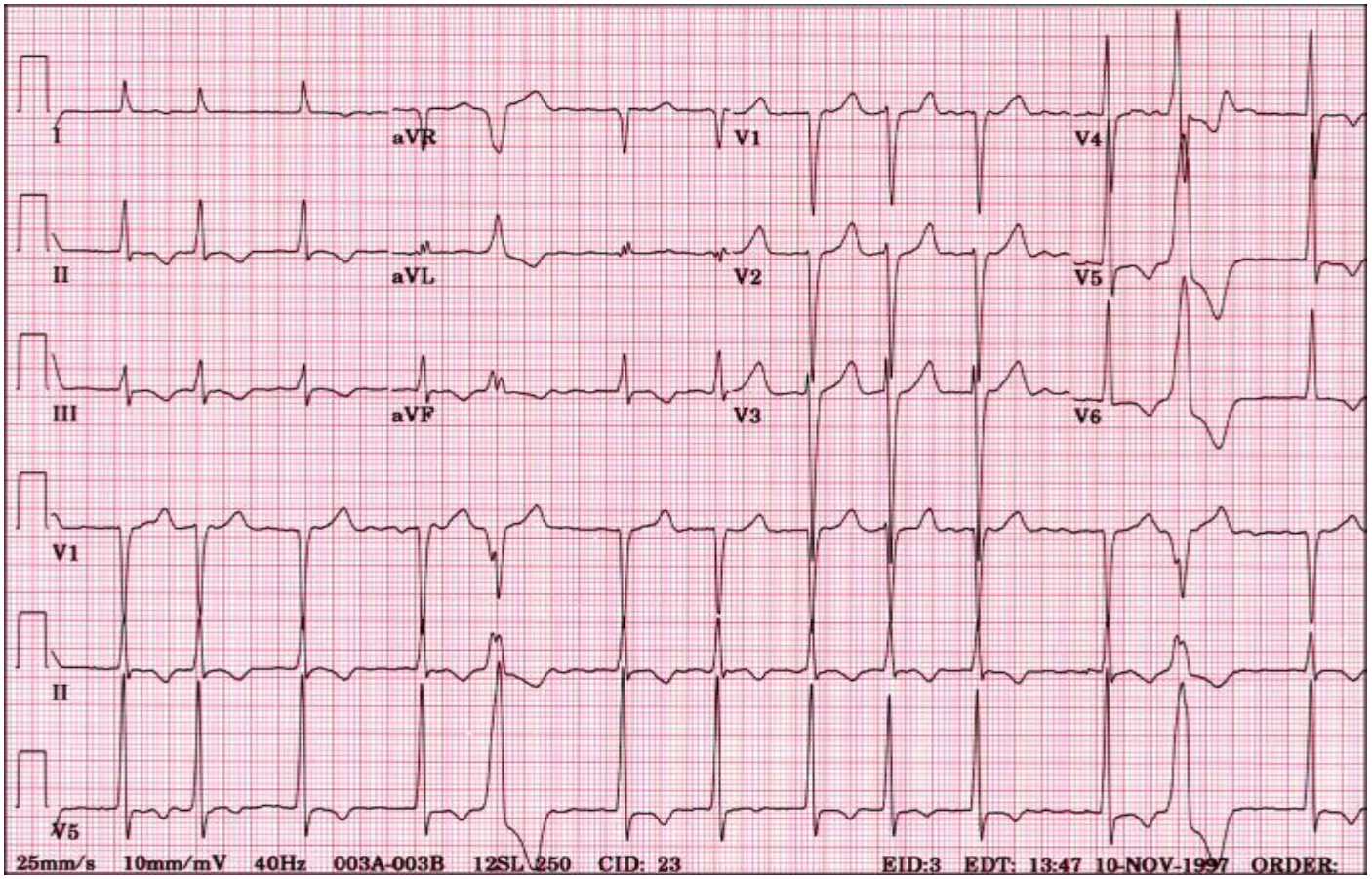


- **Vent Rate 55 BPM**
  PR Interval ~202 mS
  QRS Duration 152 mS
  QT/QTc 484/463 mS
  P-R-T axes 70 73 43
-
- **Comments:**
  Sinus Bradycardia with 2:1 AV Block (note P waves in V2)
  Borderline 1st Degree AV Block (for conducted beats)
  Right Bundle Branch Block

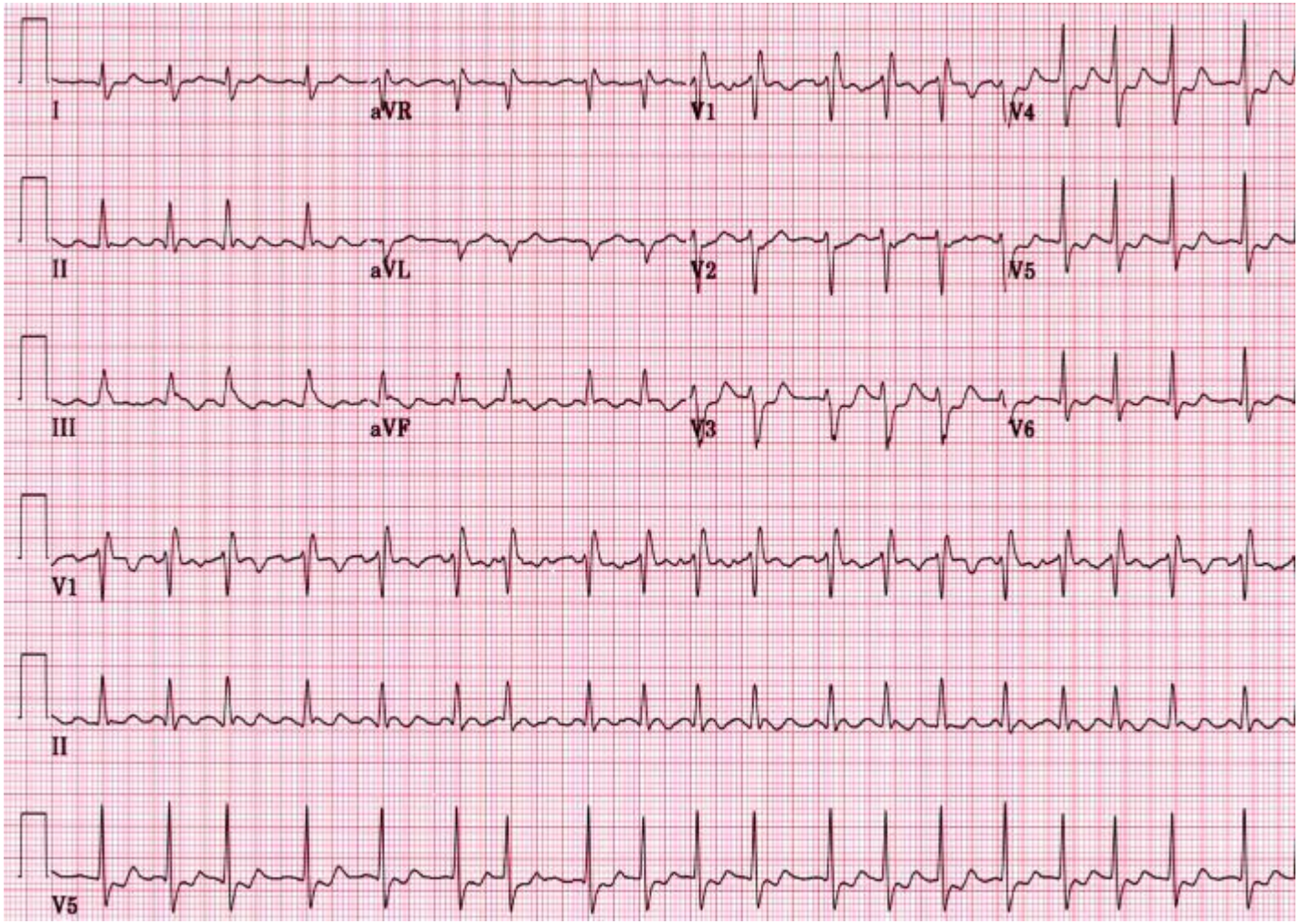


Vent Rate 108 BPM
PR Interval 132 mS
QRS Duration 74 mS
QT/QTc 298/399 mS
P-R-T axes 38 17 24

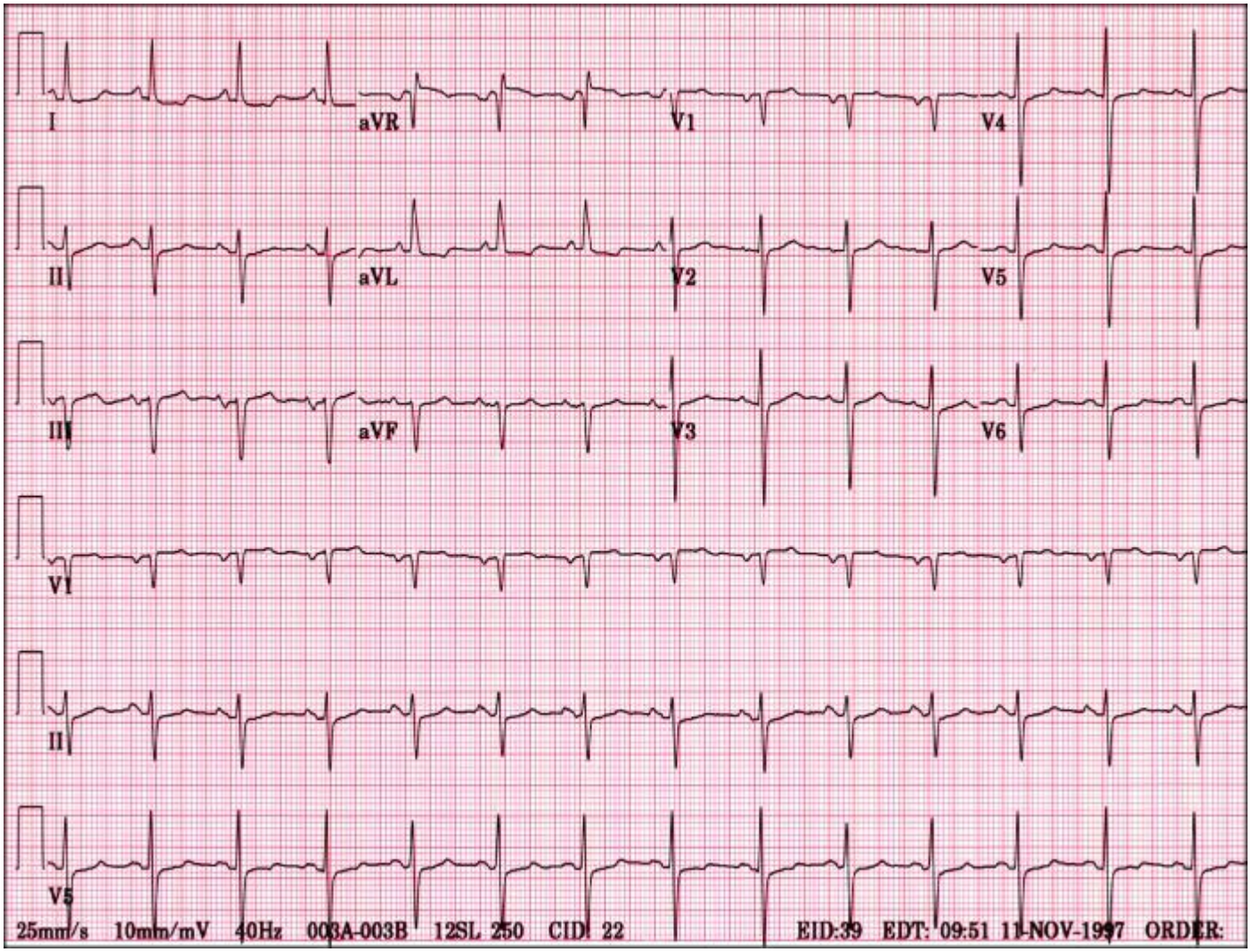
Comments:
Sinus Tachycardia
Anterior MI, Age Undetermined (note poor R wave progression)



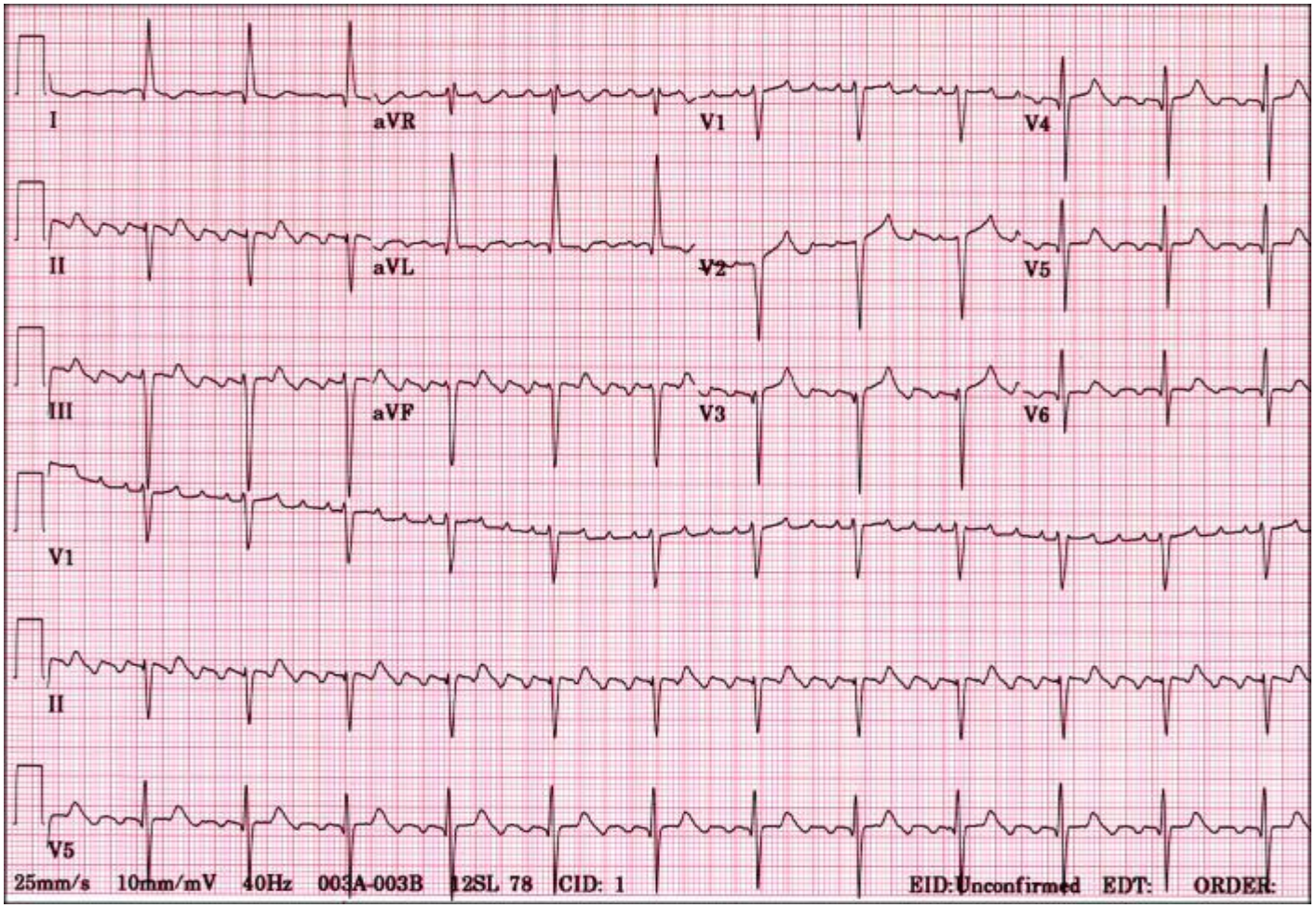
- **Vent Rate 82 BPM**
  PR Interval * mS
  QRS Duration 110 mS
  QT/QTc 416/486 mS
  P-R-T axes * 41 -102
-
- **Comments:**
  Atrial Fibrillation
  Left Ventricular Hypertrophy
  Inferolateral Ischemia
  Occasional Premature Ventricular Contractions



- **Vent Rate 121 BPM**
  PR Interval * mS
  QRS Duration 134 mS
  QT/QTc 362/514 mS
  P-R-T axes * 90 -21
-
- **Comments:**
  Atrial Flutter with Variable 2:1 and 3:1 Block

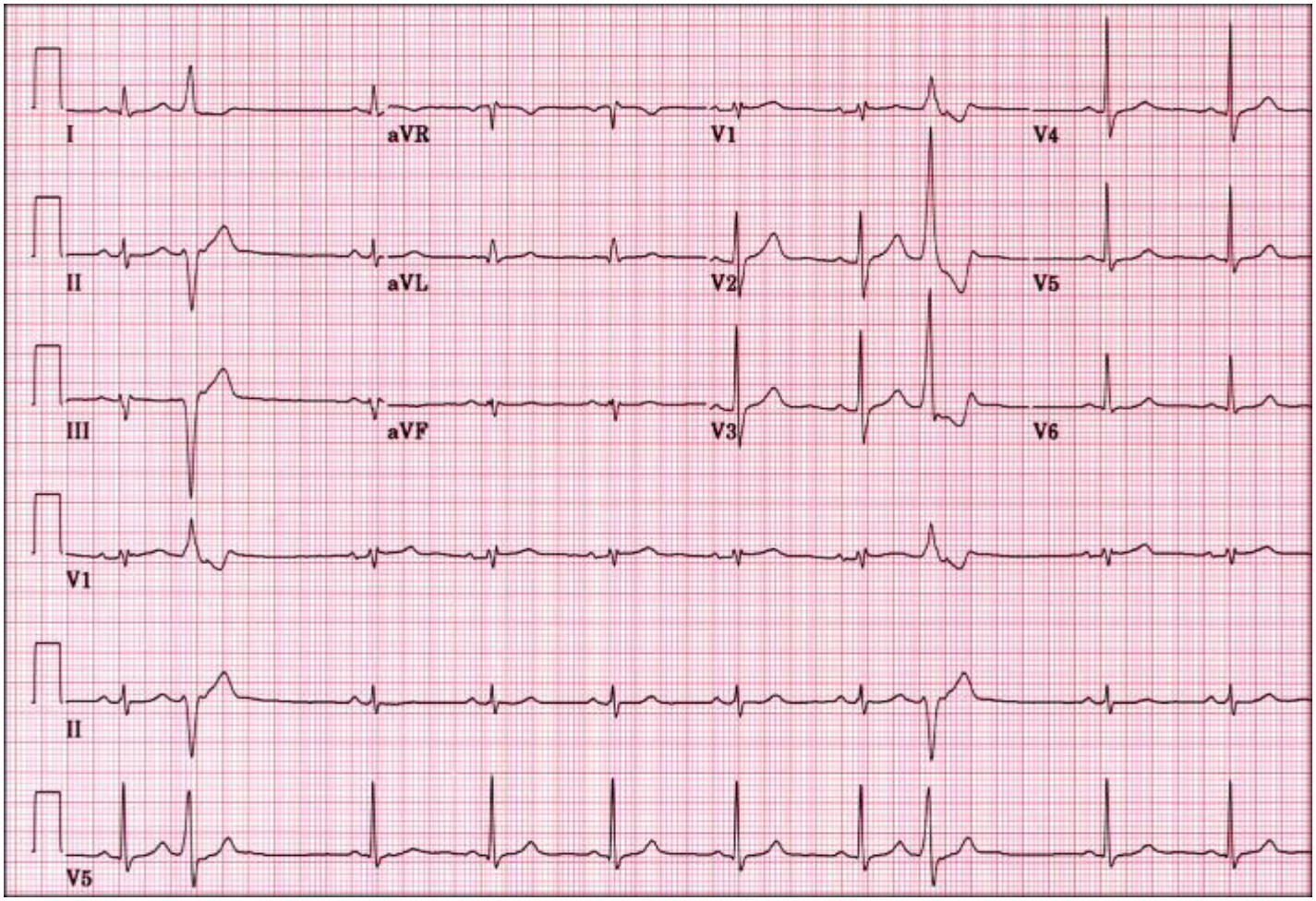


- **Vent Rate 86 BPM**
  PR Interval 160 mS
  QRS Duration 84 mS
  QT/QTc 370/442 mS
  P-R-T axes 19 -43 110
-
- **Comments:**
  Sinus Rhythm
  Left Atrial Enlargement
  Left Anterior Hemiblock

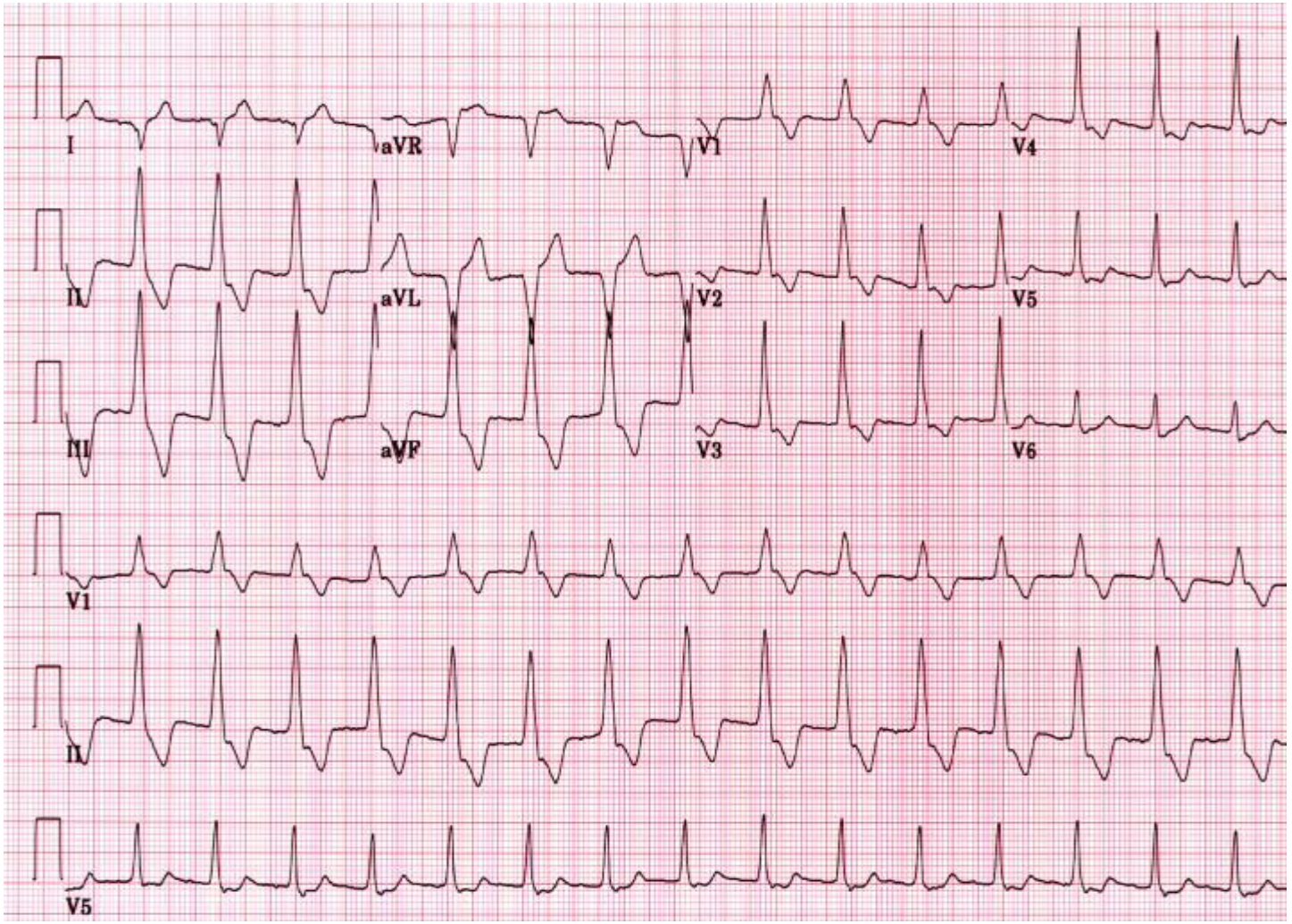


Vent Rate 76 BPM
PR Interval * mS
QRS Duration 108 mS
QT/QTc 392/441 mS
P-R-T axes -121 -55 92

Comments:
Atrial Flutter with 4:1 AV Block
Left Ventricular Hypertrophy
Left Anterior Hemiblock



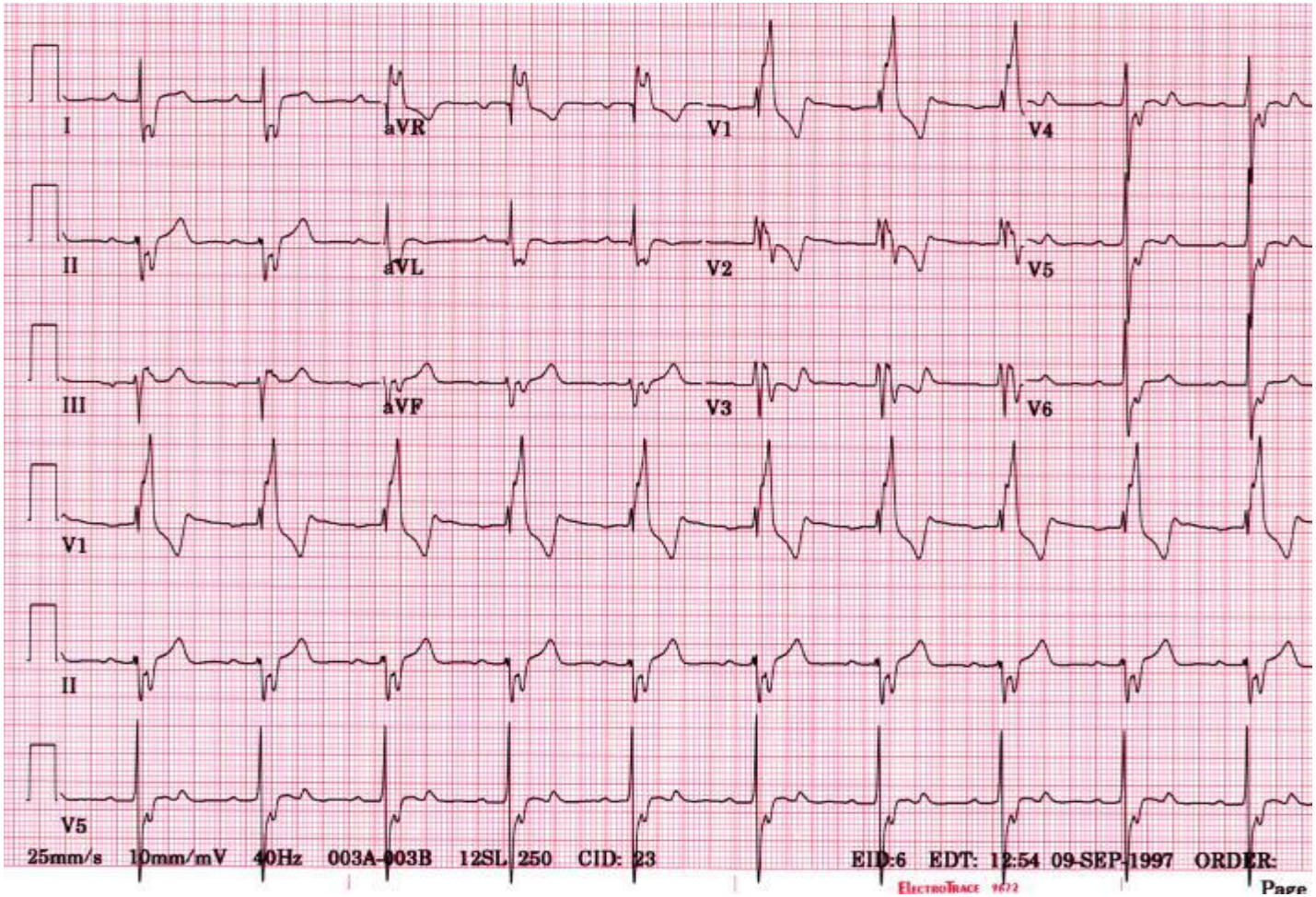
- **Vent Rate 62 BPM**
  PR Interval 164 mS
  QRS Duration 106 mS
  QT/QTc 420/426 mS
  P-R-T axes 54 -13 22
-
- **Comments:**
  Sinus Rhythm
  Occasional Monomorphic Premature Ventricular Contractions
  Incomplete Right Bundle Branch Block



Vent Rate 96 BPM
PR Interval * mS
QRS Duration 134 mS
QT/QTc 368/464 mS
P-R-T axes * 101 -71

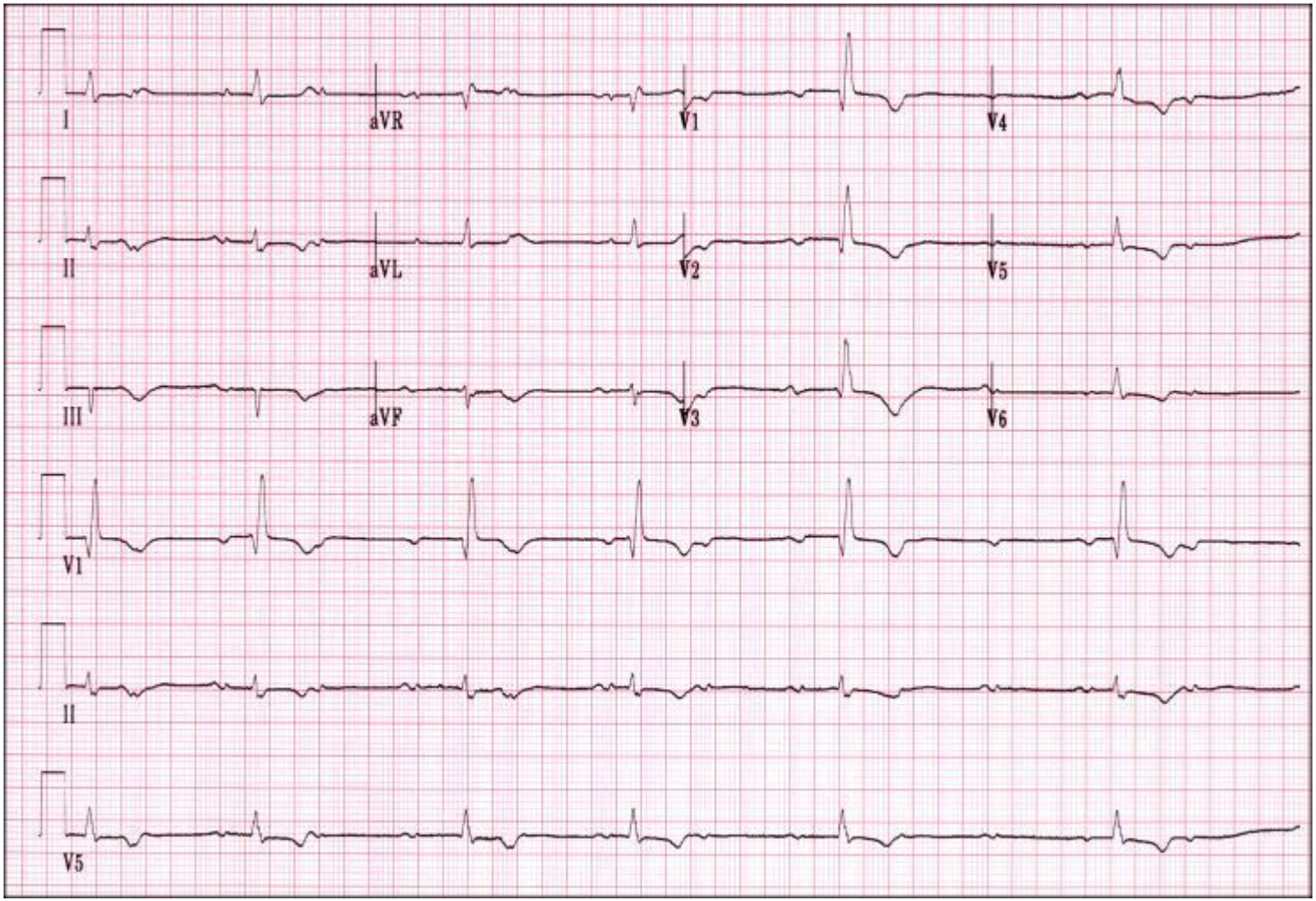
Comments:

Accelerated Idioventricular Rhythm

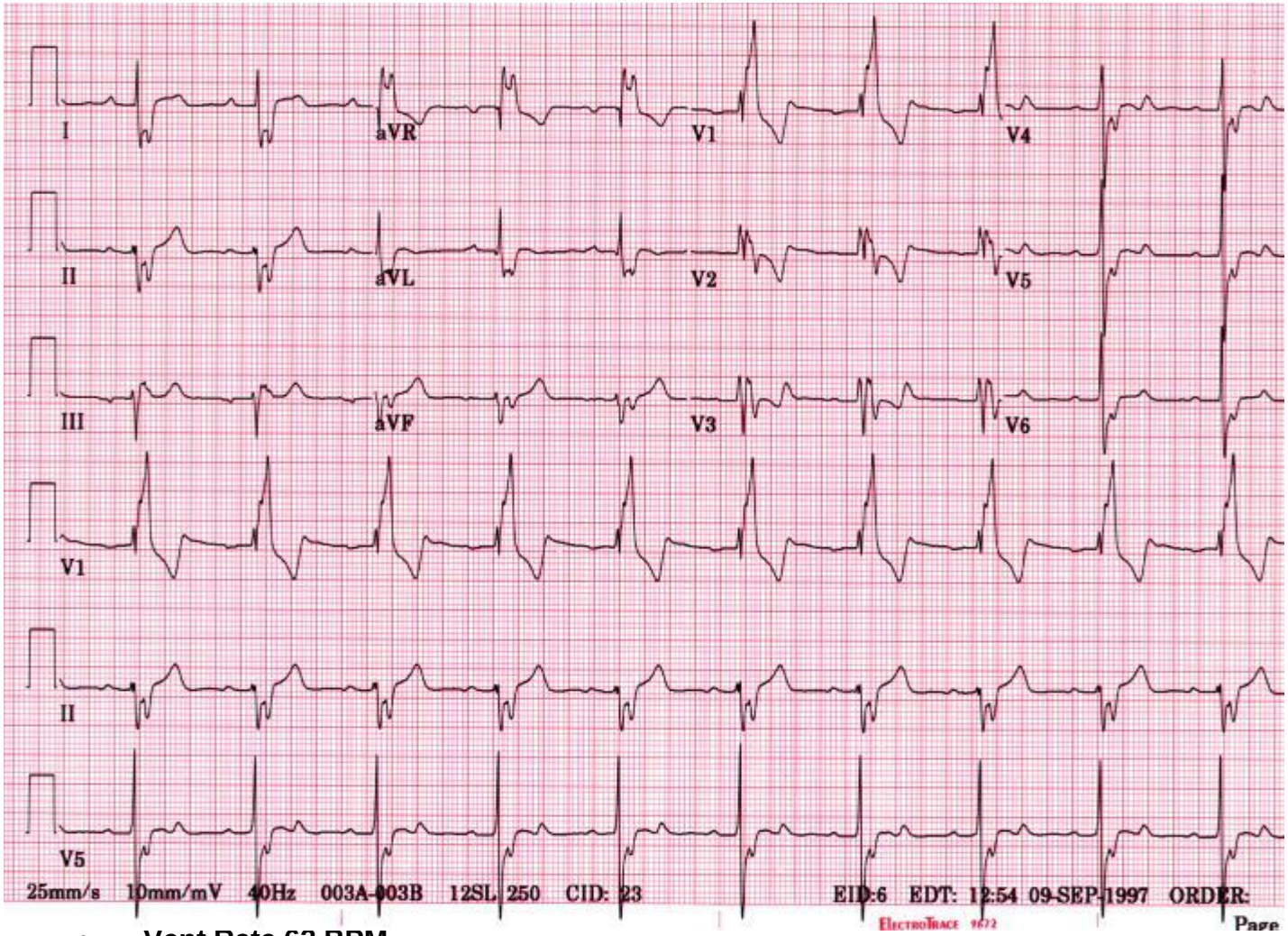


Vent Rate 62 BPM
PR Interval 218 mS
QRS Duration 184 mS
QT/QTc 462/468 mS
P-R-T axes 23 -93 67

Comments:
Sinus Rhythm
1st Degree AV Block
Right Bundle Branch Block

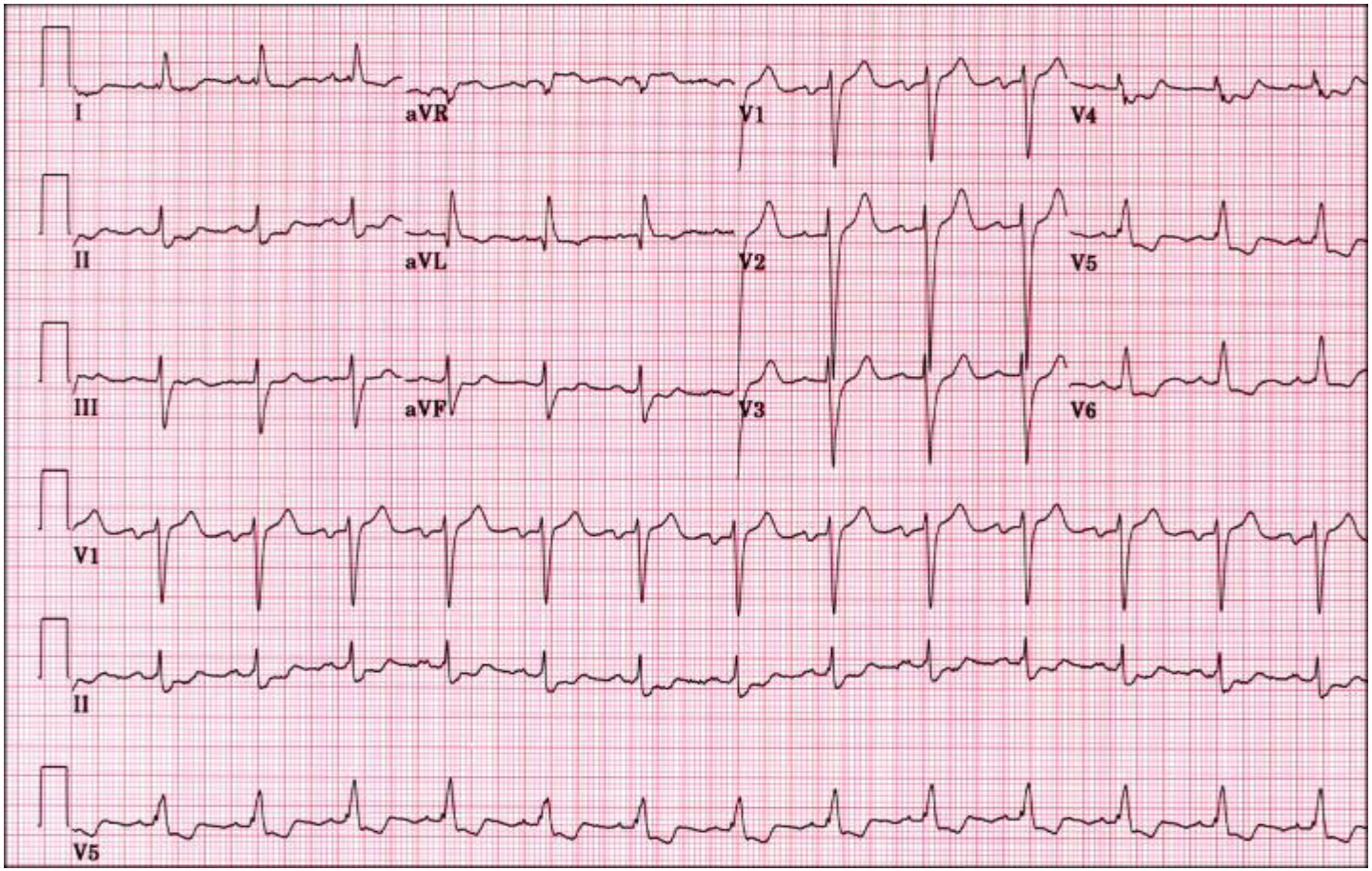


- **Vent Rate 35 BPM**
  PR Interval * mS
  QRS Duration 132 mS
  QT/QTc 612/467 mS
  P-R-T axes * -33 -70
-
- **Comments:**
  3rd Degree AV Block



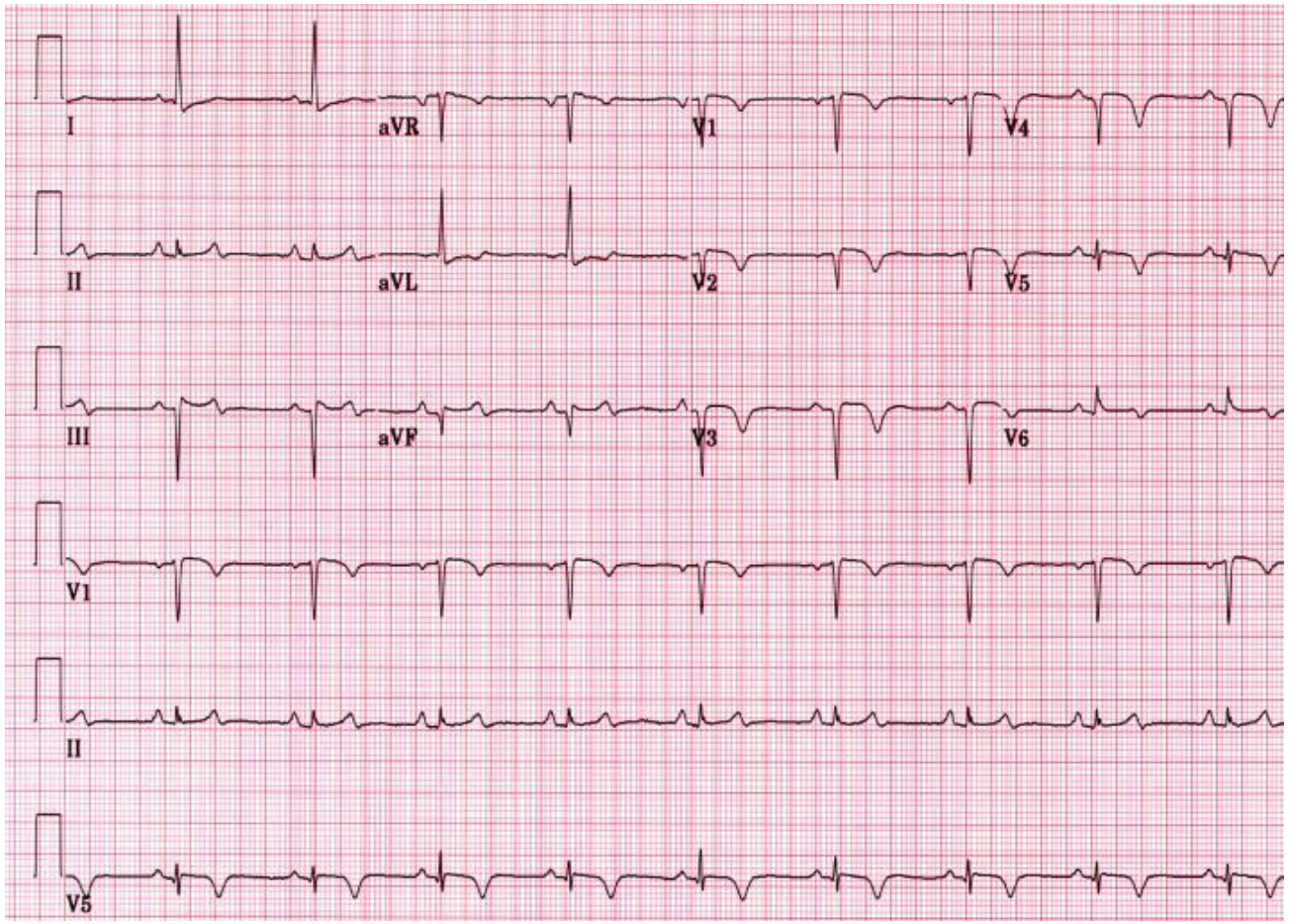
- **Vent Rate 62 BPM**
  PR Interval 218 mS
  QRS Duration 184 mS
  QT/QTc 462/468 mS
  P-R-T axes 23 -93 67
-
- **Comments:**
  Sinus Rhythm
  1st Degree AV Block

  Right Bundle Branch Block

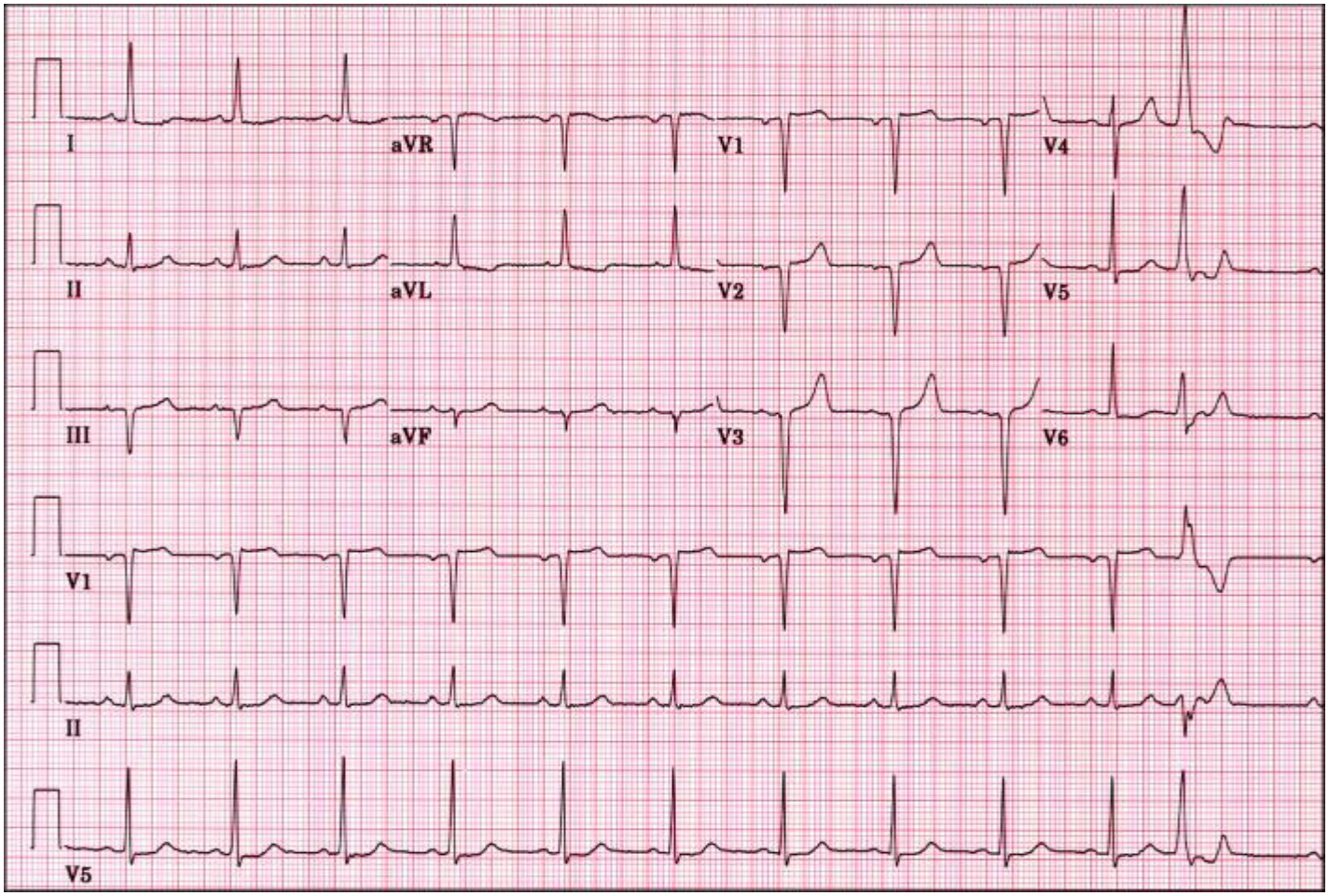


- **Vent Rate 82 BPM**
  PR Interval 190 mS
  QRS Duration 142 mS
  QT/QTc 380/443 mS
  P-R-T axes 42 -11 137
-
- **Comments:**
  Sinus Rhythm
  Left Atrial Enlargement

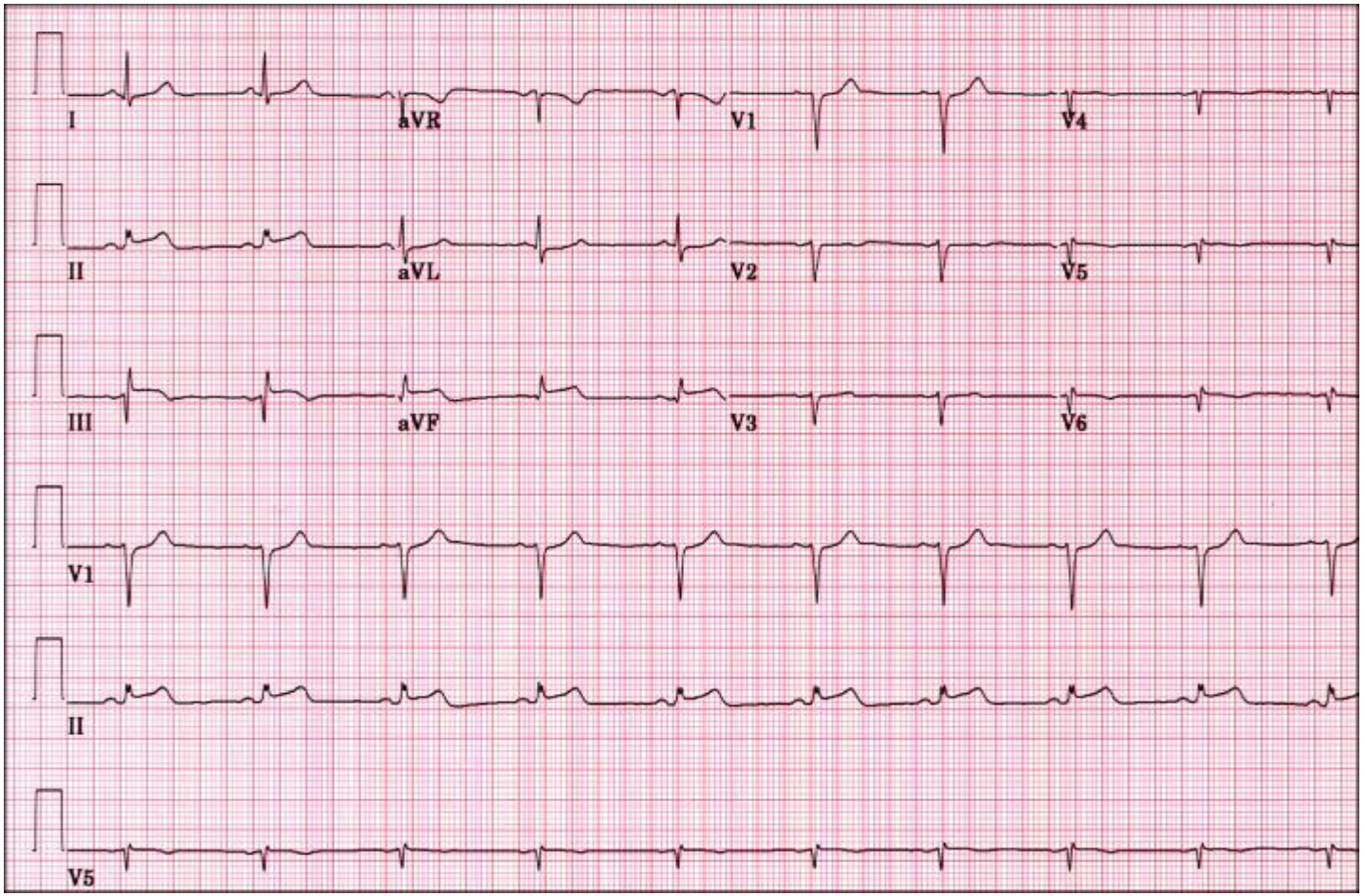
  Left Bundle Branch Block



- **Vent Rate 57 BPM**
  PR Interval 164 mS
  QRS Duration 84 mS
  QT/QTc 448/436 mS
  P-R-T axes 67 -18 79
-
- **Comments:**
  Sinus Bradycardia
  Inferior MI, Age Undetermined
  Anterior MI, Age Undetermined

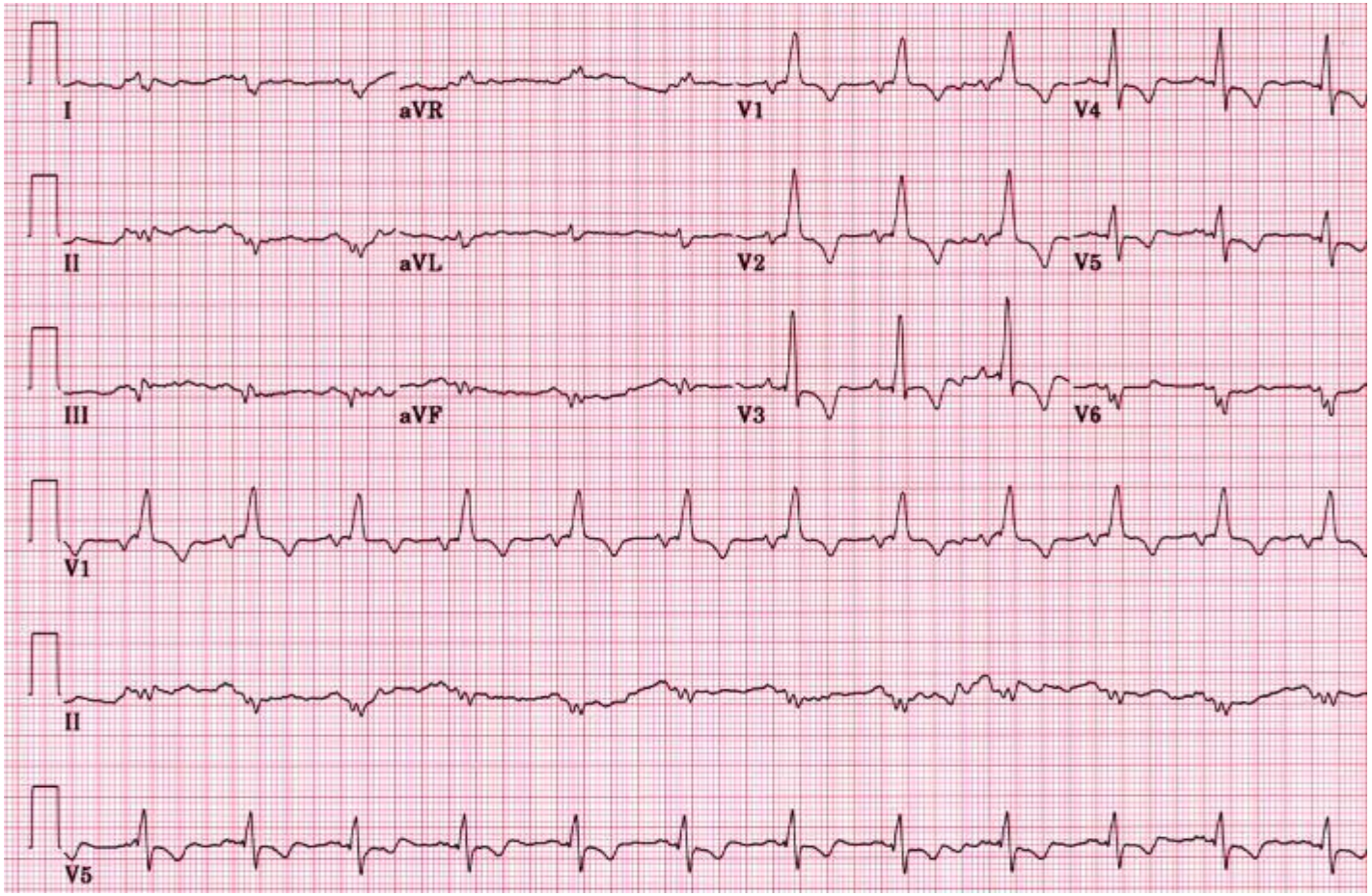


- **Vent Rate 71 BPM**
  PR Interval 162 mS
  QRS Duration 82 mS
  QT/QTc 406/441 mS
  P-R-T axes 38 -5 102
-
- **Comments:**
  Sinus Rhythm
  Anteroseptal MI, Age Undetermined
  Occasional Premature Ventricular Contractions

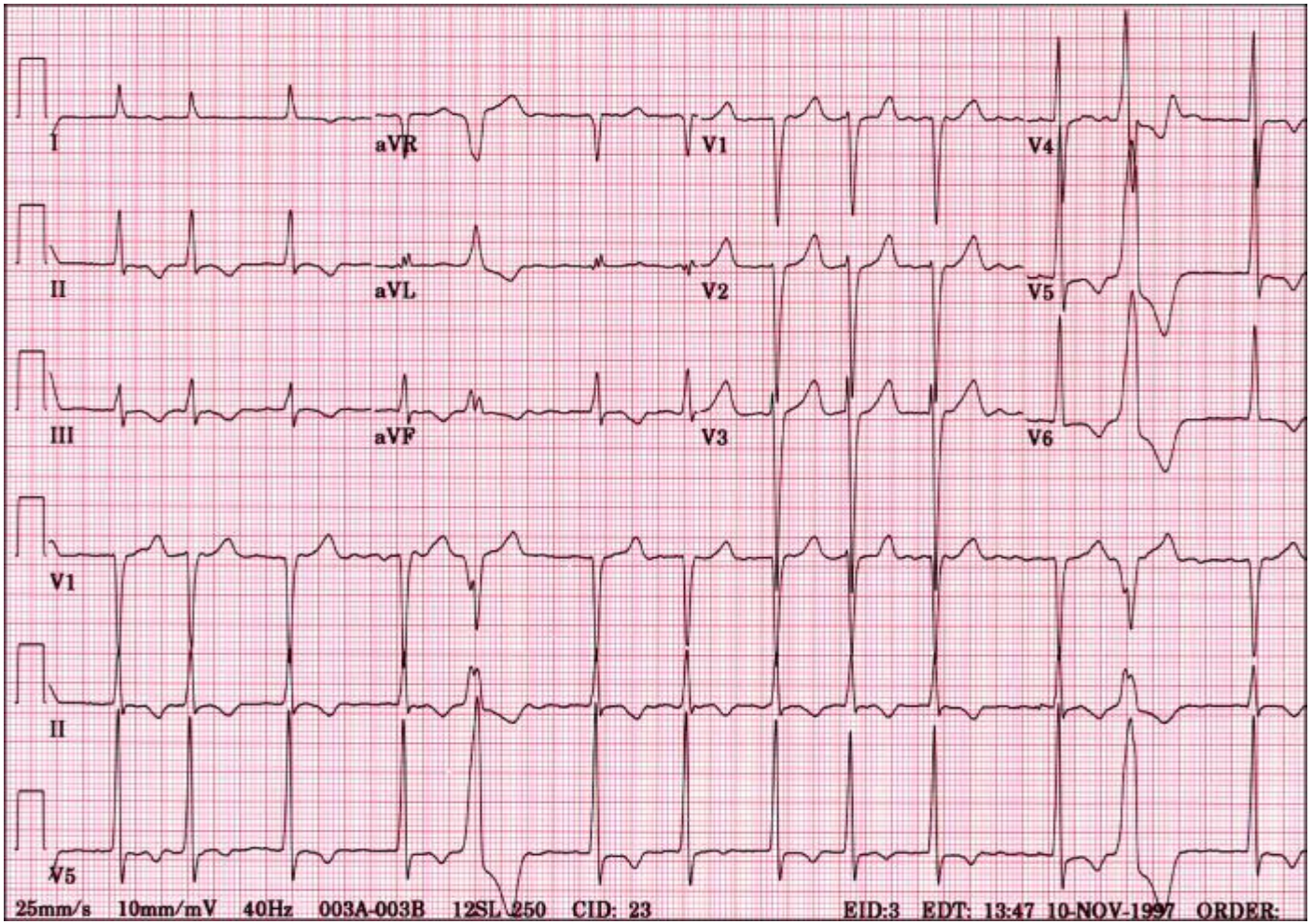


- **Vent Rate 59 BPM**
  PR Interval 138 mS
  QRS Duration 80 mS
  QT/QTc 418/413 mS
  P-R-T axes 28 31 47
-
- **Comments:**
  Sinus Bradycardia
  Acute Inferior MI

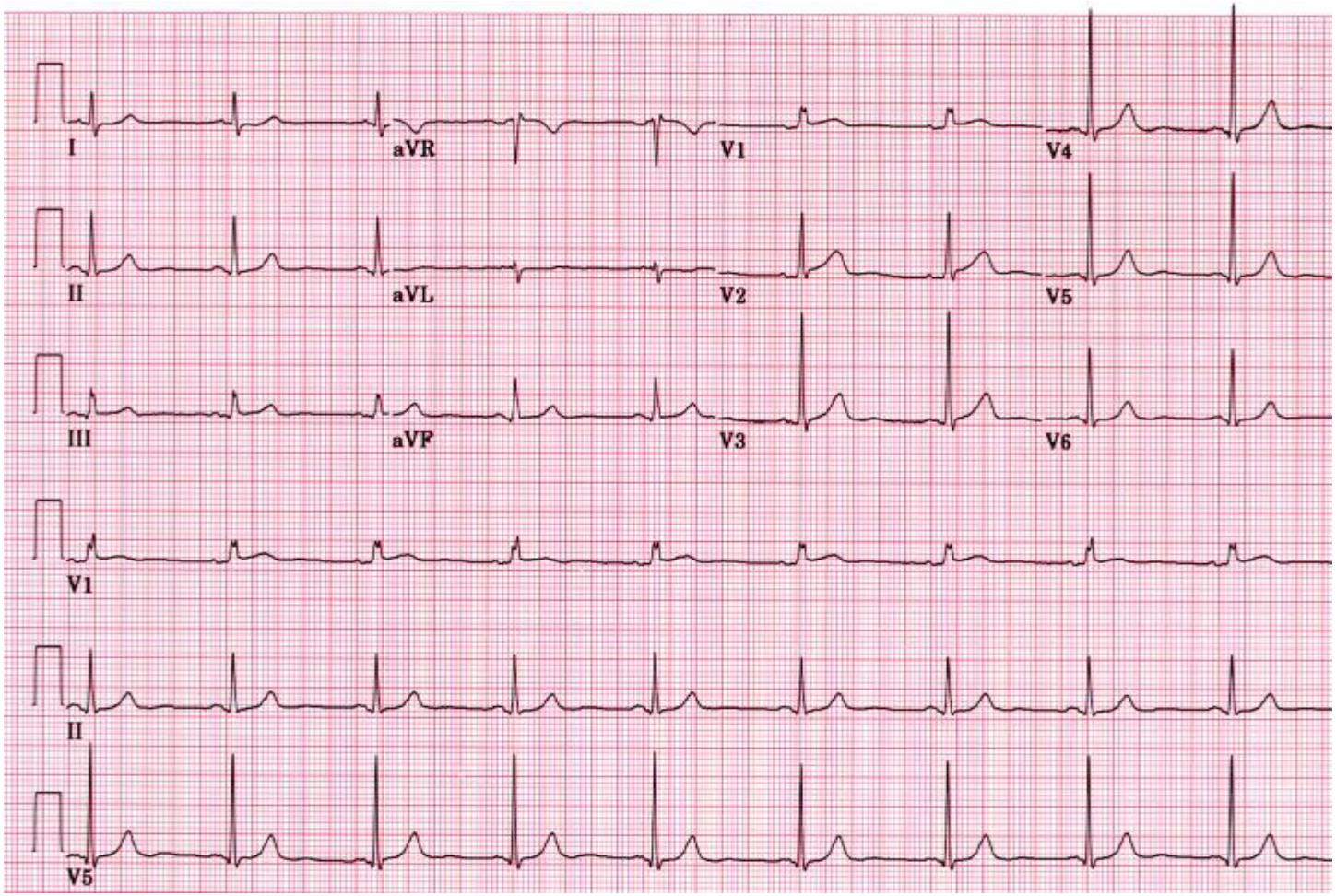
  Anterolateral MI, Age Undetermined



- **Vent Rate 75 BPM**
  PR Interval 154 mS
  QRS Duration 128 mS
  QT/QTc 408/455 mS
  P-R-T axes 54 -148 180
-
- **Comments:**
  Sinus Rhythm
  Borderline Left Atrial Enlargement
  Right Bundle Branch Block
  Inferior MI, Age Undetermined

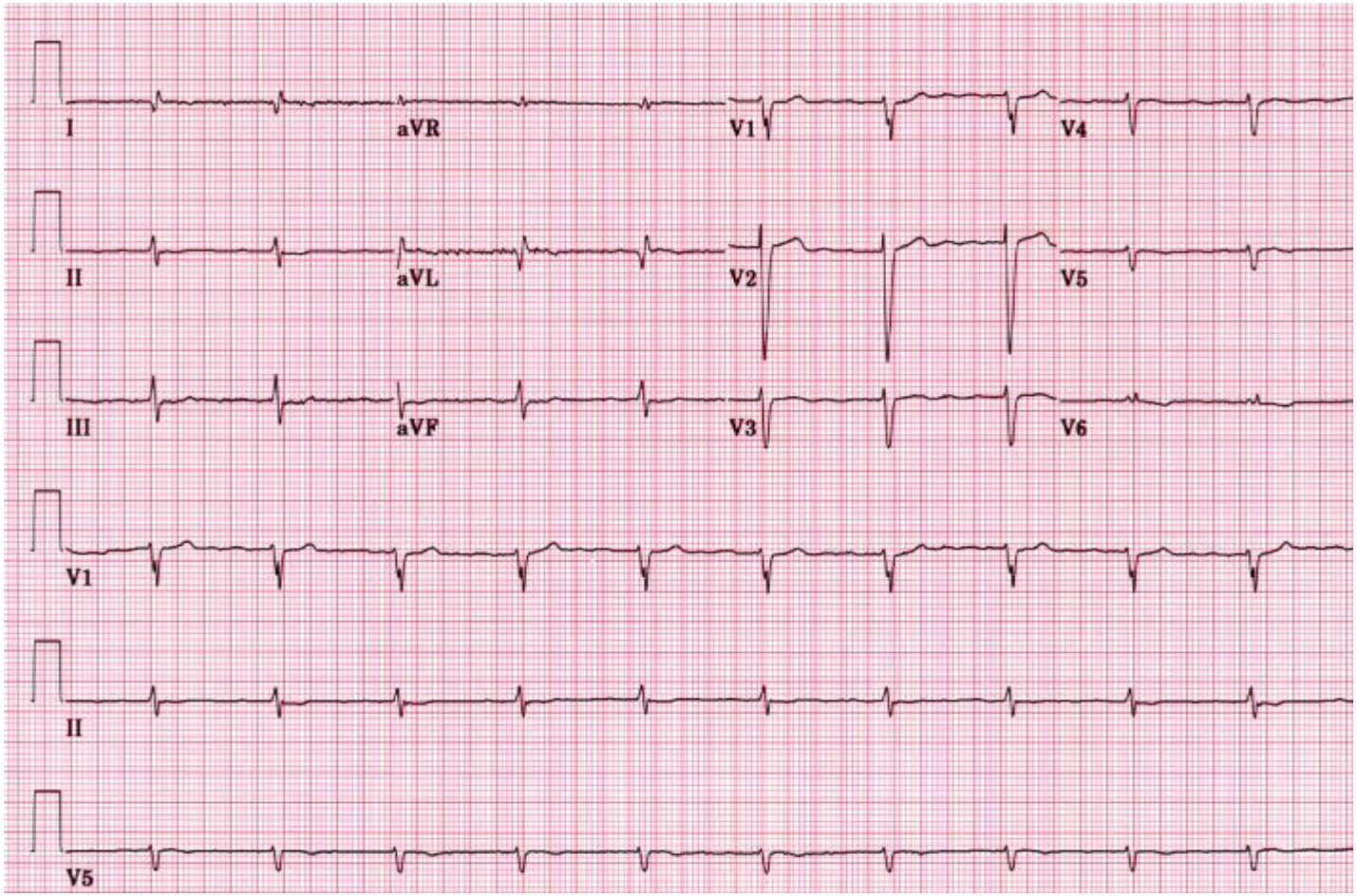


- **Vent Rate 82 BPM**
  PR Interval * mS
  QRS Duration 110 mS
  QT/QTc 416/486 mS
  P-R-T axes * 41 -102
-
- **Comments:**
  Atrial Fibrillation
  Left Ventricular Hypertrophy
  Inferolateral Ischemia
  Occasional Premature Ventricular Contractions



Vent Rate 54 BPM
PR Interval 136 mS
QRS Duration 86 mS
QT/QTc 418/396 mS
P-R-T axes 53 63 68

Comments:
Sinus Bradycardia
Posterior MI, Age Undetermined
Incomplete Right Bundle Branch Block



- **Vent Rate 65 BPM**
  PR Interval * mS
  QRS Duration 102 mS
  QT/QTc 390/405 mS
  P-R-T axes * 152 -176
-
- **Comments:**
  Junctional Rhythm

  Lateral MI, Age Undetermined